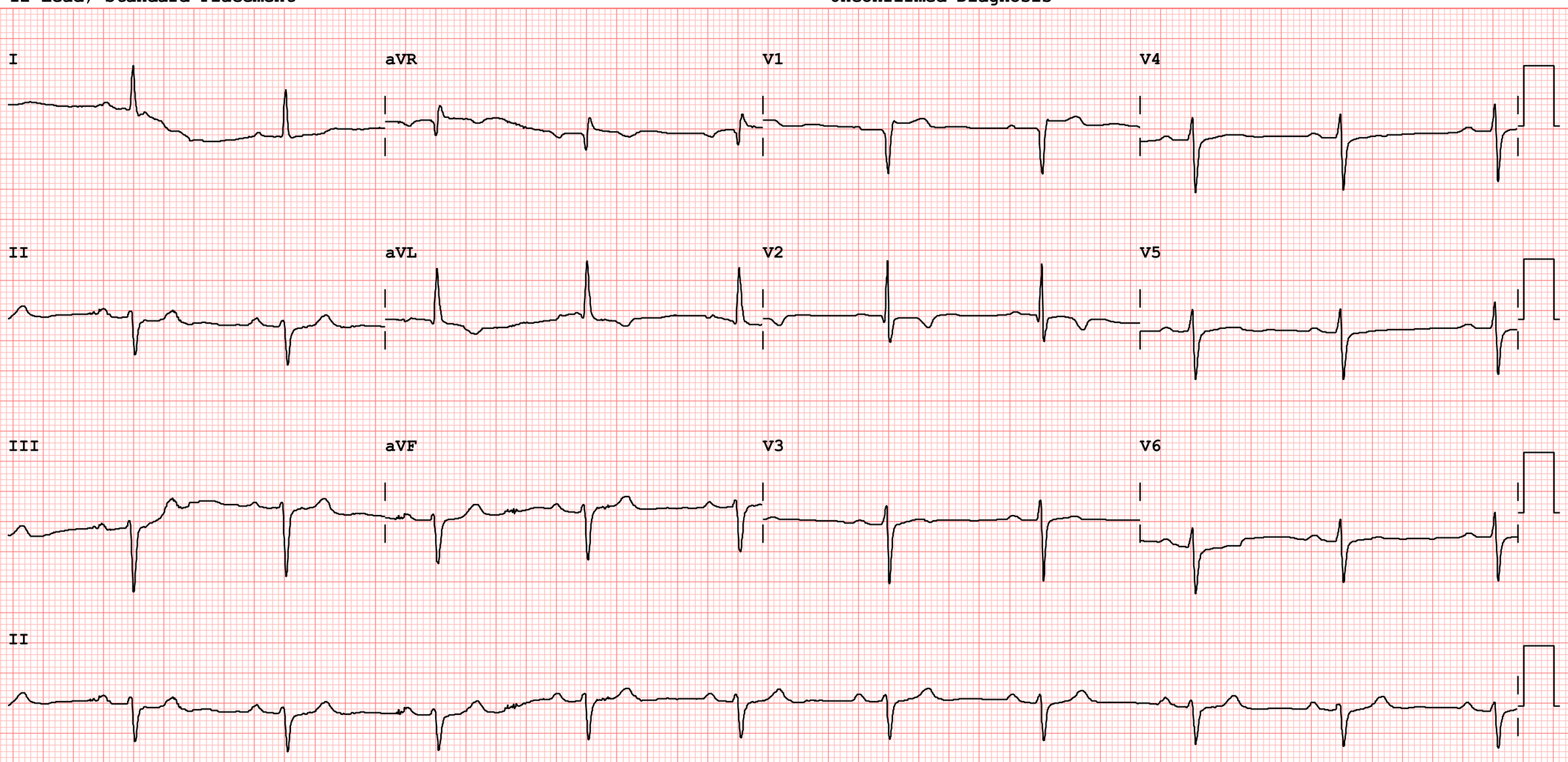
RESOJU RAMACHARY 30/01/2024 11:39:49

65 Years Male SRINIVASA HEART CENTRE,HNK,WGL.

Rate	60	. SINUS RHYTHM.....normal P axis, V-rate 50- 99
RR	1000	. LEFT ANTERIOR FASCICULAR BLOCK.....axis(240,-40), init forces inf
PR	197	. ABNORMAL R-WAVE PROGRESSION, LATE TRANSITION.....QRS area<0 in V5/V6
QRSD	94	. NONSPECIFIC REPOL ABNORMALITY, DIFFUSE LEADS.....ST dep, T flat/neg, ant/lat/inf
QT	376	. BASELINE WANDER IN LEAD(S) V3,V4,V5,V6
QTcB	376	
QTcF	376	
--AXIS--		
P	41	
QRS	-60	
T	104	

- ABNORMAL ECG -

12 Lead; Standard Placement Unconfirmed Diagnosis



Device: Speed: 25 mm/sec Limb: 10 mm/mV Chest: 10.0 mm/mV F 60~ 0.15-150 Hz 100B CL P?